

IMAGES AND VIDEOS

latrogenic reverse takotsubo cardiomyopathy

Rogério Teixeira MD^{1,2}, Manuel Sousa MD³, Catarina Amorim MD⁴ and Miguel Ribeiro MD1

¹Departamento de Medicina, Serviço de Cardiologia, Hospital Beatriz Ângelo, Avenida Carlos Teixeira - 3, 2674-514 Loures, Portugal

Correspondence should be addressed to R Teixeira **Email**

rogeriopteixeira@gmail.com

A 47-year-old woman with a history of ischemic stroke and dyslipidemia presented with severe gastrointestinal (GI) symptoms that lasted for a week. The abdominal CT was normal, but due to persistent complaints, she was admitted for clinical monitoring.

Intravenous β-blockers were administered for a sinus tachycardia. Soon after esmolol, acute cardiac failure ensued with prompt progression to cardiogenic shock. Owing to acute respiratory failure, the patient was mechanically ventilated and inotropes were started. Electrocardiogram showed no signs of myocardial ischemia (Fig. 1), with a slight prolongation of the QTc interval

(479 ms). A mild troponin I elevation was detected $(8.2 \mu g/l)$ and the nt-pro BNP levels were 12 706 pg/ml.

The transthoracic echocardiogram (TTE) was performed after the clinical diagnosis of acute heart failure, which revealed a non-dilated left ventricle (LV) with severe systolic dysfunction. Apical segments had a preserved contractility, contrary to the mid-basal ones, which was not supportive of a coronary event. Moderate functional mitral regurgitation (MR) was identified (Figs 2, 3 and Videos 1, 2).

A coronary angiogram revealed no significant disease and a LV angiogram confirmed severe systolic

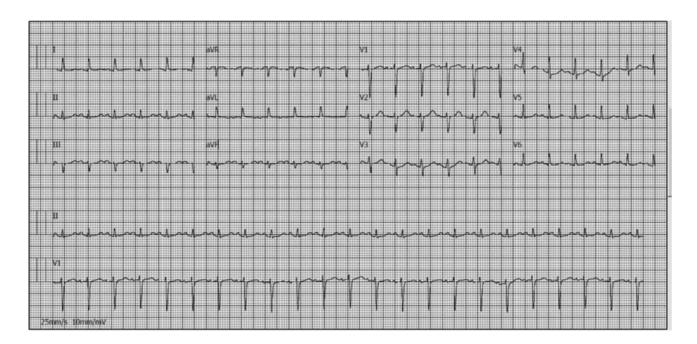

Figure 1 ECG after acute heart failure onset. Sinus tachycardia. No signs of myocardial ischemia.





²Faculdade de Medicina Universidade de Coimbra, Coimbra, Portugal

³Departamento de Medicina, Serviço de Medicina Intensiva, Hospital Beatriz Ângelo, Loures, Portugal

⁴Departamento de Medicina, Serviço de Medicina Interna, Hospital Beatriz Ângelo, Loures, Portugal

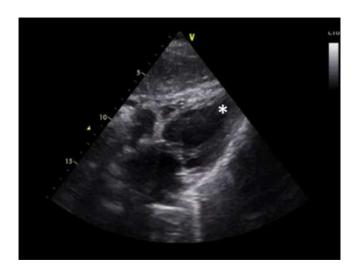

Figure 2Initial TTE sub-costal view, end-systolic frame. Non-dilated LV and severe LV systolic dysfunction are observed. Preserved contractility of the apical segments can be noticed (asterisk).

dysfunction, with MR. Similar to the TTE, a wall motion pattern of preserved apical contractility was recognized (Fig. 4 and Video 3).

The subsequent clinical evolution was excellent. The TTE, performed 72 h after admission, showed a normal LV systolic function with no wall motion abnormalities and no MR (Videos 4 and 5). The nt-pro BNP decreased to 6917 pg/ml. Improvements were also registered two weeks later through cardiac MRI evaluation, and no myocardial edema, fibrosis, or infarction was identified (Fig. 5 and Video 6).

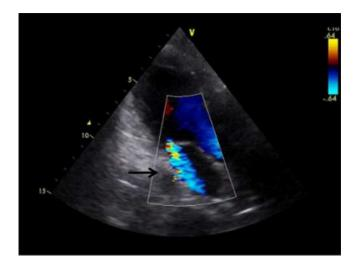

Figure 3
Initial TTE apical three-chamber view. Functional MR can be noticed.

Video 1

Initial TTE sub-costal view. Non-dilated LV and severe LV dysfunction, normal LV wall thickness, preserved LV apical contractility, and mid- to base akinesis of the LV are indicated. Download Video 1 via http://dx.doi.org/10.1530/ERP-14-0009-v1

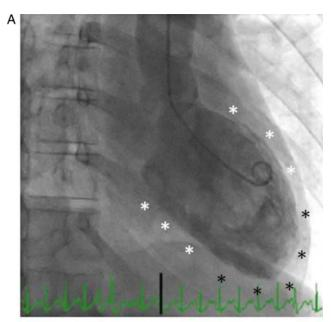

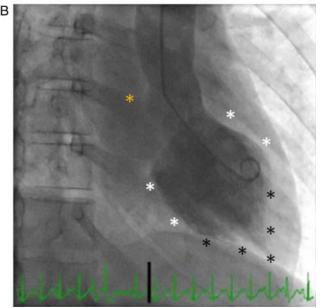

Figure 4LV angiogram end-diastolic (A) and end-systolic (B) frames. Akinesis of the mid- and base segments of the LV anterior and inferior walls (white asterisks) is indicated. Preserved apical contractility (black asterisks) and MR (yellow asterisks) can also be observed.

www.echorespract.com



Video 2

TTE apical three-chamber view, showing functional MR. Download Video 2 via http://dx.doi.org/10.1530/ERP-14-0009-v2

Video 3

LV angiogram. There is a preserved LV apical contractility, in contrast to the mid- to base akinesis. Functional MR can also be noticed. Download Video 3 via http://dx.doi.org/10.1530/ERP-14-0009-v3

Video 4

TTE apical four-chamber view 48 h after heart failure onset, with complete recovery of LV dysfunction and wall motion abnormalities. Download Video 4 via http://dx.doi.org/10.1530/ERP-14-0009-v4

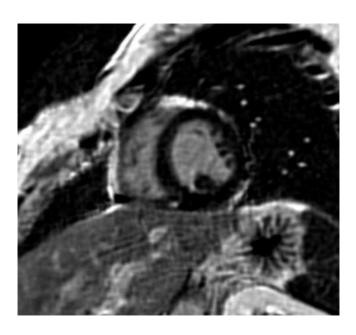

Figure 5
Two weeks after acute heart failure onset, no significant changes were noted in the cardiac late gadolinium enhancement imaging.

Video 5

TTE apical three-chamber view, 48 h after heart failure onset. Complete resolution of the MR can be noticed. Download Video 5 via http://dx.doi.org/10.1530/ERP-14-0009-v5

Video 6

Cardiac MRI after 2 weeks. True fast imaging with steadystate free precession four-chamber view. Normal LV systolic function and no wall motion abnormalities could be observed. Download Video 6 via http://dx.doi.org/10. 1530/ERP-14-0009-v6

We hypothesize that the cause of the non-apical ballooning syndrome was a combination of esmolol and a preceding stress, due to a GI illness with sympathetic stimulation.

Declaration of interest

The authors declare that there is no conflict of interest that could be perceived as prejudicing the impartiality of the research reported.

Funding

This research did not receive any specific grant from any funding agency in the public, commercial or not-for-profit sector.

Acknowledgements

The authors thank: Diogo Torres MD, Hospital Santa Maria, Lisbon, for performing the cardiac catheterization; and Hugo Marques MD, Hospital da Luz, Lisbon, for performing the cardiac MRI.

Received in final form 13 June 2014 Accepted 19 June 2014

www.echorespract.com I3