GE – Portuguese Journal of Gastroenterology

Clinical Case Study

GE Port J Gastroenterol DOI: 10.1159/000518587 Received: April 23, 2021 Accepted: July 8, 2021 Published online: September 15, 2021

Endogenous Endophthalmitis and Liver Abscess: A Metastatic Infection or a Coincidence?

Catarina Correia^a Sandra Lopes^a Sofia Mendes^a Nuno Almeida^{a, b} Pedro Figueiredo^{a, b}

^aGastroenterology Department, Coimbra University Hospital Center, Coimbra, Portugal; ^bFaculty of Medicine, University of Coimbra, Coimbra, Portugal

Keywords

Endogenous endophthalmitis · Pyogenic liver abscess · Percutaneous drainage · *Klebsiella pneumoniae*

Abstract

Klebsiella pneumoniae is a gram-negative pathogen that is a common cause of severe infections, including pyogenic liver abscess. Dissemination of K. pneumoniae to other organs, including the eye, is associated with significant morbidity and mortality. In the particular case of endogenous endophthalmitis (EE) by K. pneumoniae the prognosis is poor. We report the case of a middle-aged female with K. pneumoniae liver abscess. The patient developed metastatic endophthalmitis that was aggressively treated with systemic antibiotics. The liver abscess resolved with antimicrobials and percutaneous transhepatic drainage, but regarding the endophthalmitis she was discharged from our hospital without recovery of her eyesight. Metastatic spread to the eye should be considered in all patients with liver abscesses who experience ocular signs and symptoms in order to establish a timely diagnosis of EE.

© 2021 Sociedade Portuguesa de Gastrenterologia Published by S. Karger AG, Basel

Endoftalmite endógena e abscesso hepático: infeção metastática ou coincidência?

Palavras Chave

Endoftalmite endógena · Abscesso hepático piogénico · Drenagem percutânea · Klebsiella pneumoniae

Resumo

A Klebsiella pneumoniae, bactéria gram-negativa, é causa comum de infeções graves, incluindo abscesso hepático piogénico. A disseminação da K. pneumoniae para outros órgãos, incluindo o olho, está associada a morbimortalidade significativas. A endoftalmite endógena por K. pneumoniae, apresenta um mau prognóstico. Apresentamos o caso de uma mulher de meia-idade com um abscesso hepático por K. pneumoniae. A paciente desenvolveu endoftalmite metastática, tratada agressivamente com antibióticos sistêmicos. O abscesso hepático foi resolvido com antibioterapia e drenagem percutânea. No que diz respeito à endoftalmite a paciente acabou por ter alta clínica sem recuperação da visão. A disseminação metastática para o olho deve ser considerada em todos os pa-

karger@karger.com www.karger.com/pjg



© 2021 Sociedade Portuguesa de Gastrenterologia Published by S. Karger AG, Basel

This is an Open Access article licensed under the Creative Commons Attribution-NonCommercial-4.0 International License (CC BY-NC) (http://www.karger.com/Services/OpenAccessLicense), applicable to the online version of the article only. Usage and distribution for commercial purposes requires written permission.

Correspondence to: Catarina Correia, catarina-jac@hotmail.com cientes com abscessos hepáticos que apresentam sinais e sintomas oculares, a fim de estabelecer um diagnóstico oportuno de endoftalmite endógena.

> © 2021 Sociedade Portuguesa de Gastrenterologia Publicado por S. Karger AG, Basel

Introduction

Klebsiella pneumoniae is a gram-negative pathogen that is a common cause of severe infections, such as pneumonia and urinary tract infections, as well as liver abscess, endophthalmitis, and meningitis [1]. Pyogenic liver abscess (PLA) caused by K. pneumoniae is an emerging infectious disease worldwide [2-4]. The highest incidence of such abscesses is reported in Asia [5]. In particular, PLA caused by serotype K1 K. pneumoniae has increased in incidence and can affect healthy adults without underlying diseases [6]. A PLA is a serious life-threatening condition, with a mortality rate of 6–14% [7, 8]. The prognosis of PLA has improved with the increased availability of imagological diagnostic methods, such as ultrasound (US) and computed tomography (CT), as well as the use of effective antibiotics. Early antibiotic treatment is essential to reduce morbidity and mortality [9]. In fact, the mortality rate of PLA was >50% before 1980 and decreased to 6.3% by 2011 [10].

Endogenous endophthalmitis (EE), a rare but devastating disease, is the most common and serious septic complication of PLA [11, 12]. EE is an infection inside the eye involving the vitreous and/or aqueous humor. EE, especially when associated with PLA caused by *K. pneumoniae*, can lead to poor outcome in terms of visual acuity (VA) [11, 12]. Little information on risk factors for EE in PLA patients is available.

We herein report a case of EE probably associated with PLA caused by *K. pneumoniae* in whom VA did not improve after treatment. We discuss the clinical characteristics and compare the case with past reports.

Case Report

A middle-aged woman presented to the emergency department of a secondary hospital with a 4-day history of fever (maximum temperature 39.5 °C), malaise, and nausea. She also reported right eye pain in the last 24 h and a disturbance in VA. She had no underlying diseases but was taking various dietary supplements.

On admission, the patient was alert, her body temperature was 38.0 °C, and her blood pressure was 88/50 mm Hg. Her right eye exhibited erythema and eyelid swelling. Her right eye VA was strongly impaired, and only her light sense was maintained. The

results of heart, respiratory, and abdominal examinations were normal. Laboratory analysis revealed an inflammatory status, with a white blood cell count of 15,500/ μ L, a C-reactive protein level of 34.6 mg/dL, and acute renal failure with a creatinine level of 3 mg/dL. A few days later blood cultures grew *K. pneumoniae* that was resistant only to fosfomycin. Table 1 summarizes the laboratory findings on admission. Chest X-ray showed elevation of the right hemidiaphragm.

Abdominal US demonstrated a 6.7-cm solid hypoechogenic nodule in the left liver possibly representing an abscess or a hydatid cyst. Abdominal CT was subsequently performed to clarify the US findings and a diagnosis of hydatid cyst was presumed. After being evaluated by an internal medicine physician and an ophthalmologist, the patient was hospitalized. Sepsis with no determined origin and uveitis of the right eye were assumed and empiric antibiotic therapy with ceftriaxone 2 g i.v. and topical dexamethasone 1 mg/mL for uveitis was initiated.

Four days later, after hemodynamic stabilization and due to worsening eye complaints (worsening of pain with more erythema and eyelid swelling without recovery of VA), the patient was transferred to a tertiary hospital for observation and guidance by ophthalmology. At this point she had exuberant chemosis of the conjunctiva, decompensated cornea, hypopyon, as well as dense and organized vitreous echoes, suggestive of endophthalmitis. She was advised about the poor prognosis regarding the recovery of VA. Eye exudate was collected for culture, later showing a negative result, and a new blood culture was also taken, with a negative result as well. An intravitreal antibiotic injection (vancomycin 0.1 mL and ceftazidime 0.1 mL) was performed, followed by vitrectomy. The patient was subsequently medicated with phenylephrine 100 mg/mL, dexamethasone 1 mg/mL, dorzolamide + timolol 20 mg/mL + 5 mg/mL, oxytetracycline 5 mg/g, brinzolamide 10 mg/mL, and cyclopentolate 10

Four days later, despite an improvement in some liver tests (AST 43 U/L, ALT 32 U/L, ALP 336 U/L, total bilirubin 8.6 µmol/L), she maintained elevated inflammatory parameters and fever. A new abdominal US was performed, which revealed a nodular lesion with slightly ill-defined, lobulated contours in the left liver lobe, with no other alterations. This lesion had mixed characteristics with echogenic and anechogenic areas. Once more, the following diagnostic options were considered: hydatid cyst in stage 4, abscess, and cystic tumor (cystadenoma). There was no dilation of the bile ducts (Fig. 1).

By now it was decided to perform a second abdominal CT, which revealed (1) dilation of the intrahepatic bile ducts, with left aerobilia and spontaneously hyperdense material in the right bile ramifications, which seemed to correspond to intrahepatic stones and (2) an organized liquid collection of lobulated contours, multiseptated and with a thickened wall measuring 6.8 × 6.3 cm of greater axis in the lateral segments of the left liver lobe. This collection presented parietal and septal enhancement and was suggestive of intrahepatic abscess (Fig. 2). In view of these findings, metronidazole 500 mg 8/8 h was added to ceftriaxone 2 g i.v. and a CT-guided drainage of the liver abscess with a 10-Fr catheter was performed and a sample was sent to culture, but the results were negative. Four days later a follow-up US revealed a small residual collection (Fig. 3) and the drain was removed. With these data it was possible to assume a diagnosis of EE of the right eye with its origin in the liver abscess.

Table 1. Laboratory findings on admission

Hematologic test		Chemistry	
White blood cells	$15.5 \times 10^3 / \mu L$	AST	86 U/L
Neutrophils	73.0%	ALT	252 U/L
Lymphocytes	5.0%	LDH	307 U/L
Monocytes	4.0%	ALP	272 U/L
Eosinophils	2.0%	Creatine kinase	38 U/L
Basophils	0.0%	Total bilirubin	23.1 μmol/L
Red blood cells	4.76×10 ⁶ /μL	Direct bilirubin	8.3 μmol/L
Hemoglobin	14.5 g/dL	Amylase	38 U/L
Platelet count Coagulation	84.10 ³ /μL	Lipase Blood urea nitrogen	22 U/L 24.1 mmol/L
Prothrombin time	89%	Creatinine	3.0 mg/dL
INR Laboratory culture	1.06	Sodium Potassium	136 mmol/L 4.2 mmol/L
Blood	Klebsiella pneumoniae	Glucose C-reactive protein	5.5 mmol/L 34.6 mg/dL

ALP, alkaline phosphatase; ALT, alanine transaminase; AST, aspartate aminotransferase; INR, international normalized ratio; LDH, lactate dehydrogenase.

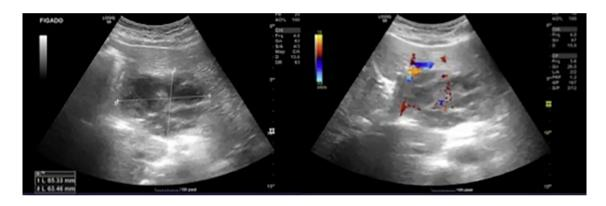

Fig. 1. Abdominal ultrasound scan showing a nodular formation with slightly ill-defined contours.

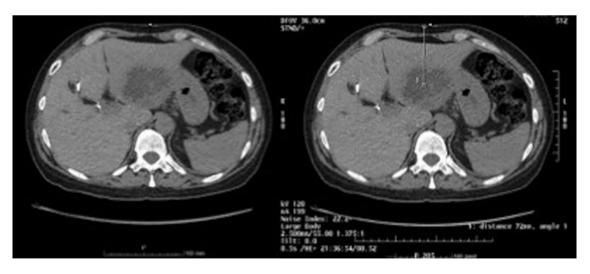

Fig. 2. Abdominal computed tomography scan showing a liver abscess.

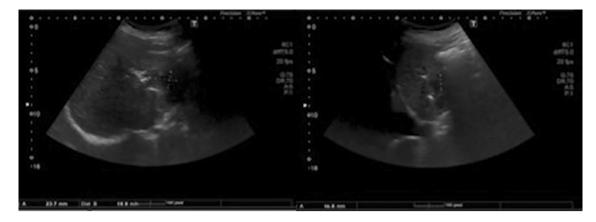

Fig. 3. Abdominal ultrasound scan.

The patient completed a total of 4 weeks of antibiotic therapy (20 days of ceftriaxone 2 g i.v. then switched to oral cefuroxime 500 mg 12/12 h and metronidazole 500 mg 8/8 h) and presented a good clinical evolution concerning the liver abscess. While still in hospital, she underwent ERCP in order to eliminate biliary lithiasis shown on the CT scan. The procedure went without complications. However, regarding endophthalmitis, she showed improvement in the eye pain complaints but did not recover VA.

The patient remains in follow-up in external consultation with imaging surveillance and periodic blood analyses. There was absence of recurrence or other complications until a current 15-month follow-up.

Discussion and Conclusion

PLA, especially when caused by K. pneumoniae, has a severe prognosis [13]. K. pneumoniae is often found in the intestinal flora of healthy individuals and can infect the liver via the portal system or intestinal epithelium [14]. K. pneumoniae is the most common bacterial isolate to cause metastatic infections [15]. Patients with K. pneumoniae hepatic abscess commonly present with fever, right upper quadrant tenderness, nausea, vomiting, diarrhea, leukocytosis, as well as elevated ALT, AST, ALP, and bilirubin. Approximately 13% of patients with a primary liver abscess develop metastatic infections, with the most common manifestations being endophthalmitis, meningitis, and cerebral abscess [5, 6, 16]. Park et al. [17] in 2015 showed that the presence of another systemic infection (OR = 6.13, p = 0.002), K. pneumoniae infection (OR = 4.29, p = 0.018), an abscess in the right superior segment (OR = 4.9, p = 0.041), and underlying diabetes mellitus (OR = 3.17, p = 0.048) were significant risk factors for EE in PLA patients.

Extrahepatic infections are occasionally the first manifestations, and a high degree of suspicion for liver abscesses is essential to avoid delays in diagnosis [18]. This is reflected in the finding that the median duration of symptoms before diagnosis is a week, with a further quarter of patients having symptoms between 1–2 weeks [19–21].

In the present case, the patient had been presenting a 4-day history of fever, malaise, and nausea, but it was the ocular manifestations that motivated the visit to the emergency department. She only went to the hospital when she already had visual impairment.

In patients with signs of sepsis and no obvious source of infection, an abdominal US must be performed as soon as possible. However, CT imaging of the liver is the most sensitive method for diagnosing an abscess [22]. CT findings suggestive of an abscess by *K. pneumoniae* include a single solid and/or multiloculated lesion, with unilobar involvement [23]. In the present case a liver lesion was identified but misinterpreted initially as a hydatid cyst. Even so, systemic antibiotic treatment was implemented with ceftriaxone 2 g i.v., although it was only optimized with metronidazole a few days later, when an imagological reevaluation suggested a hepatic abscess. CT imaging was essential for diagnosis, but the first image interpretation favored a hydatid cyst. Hydatid cyst is a differential diagnosis of liver abscess; regarding imagological findings it usually presents as a fluid density cyst, with frequent peripheral focal areas of calcification, which usually indicates no active infection if completely circumferential. Septa and daughter cysts may be visualized. The water-lily sign indicates a cyst with a floating, undulating membrane, caused by a detached endocyst. It may also show hyperdense internal septa within a cyst showing a spoke-wheel pattern. The fluid is of variable attenuation,

depending on the amount of proteinaceous debris. It may show dilated intrahepatic bile ducts due to compression or rupture of the cyst into bile ducts [24]. Liver abscesses generally appear as peripherally enhancing, centrally hypoattenuating lesions. Occasionally they appear solid or contain gas. The gas may be in the form of bubbles or airfluid levels. Segmental, wedge-shaped, or circumferential perfusion abnormalities, with early enhancement, may be seen [25]. A second evaluation of the first CT scan would probably be useful. Additionally, CT revealed the etiology of the abscess since intrahepatic biliary stones were identified. Taking into account the existence of calculi of the intrahepatic biliary tree, aerobilia, dilation of the bile ducts, and elevation of ALP, this is the most likely cause for the occurrence of intrahepatic abscess and the patient was proposed to undergo an ERCP in order to eliminate biliary lithiasis shown on the CT scan.

Association with thrombophlebitis and hematogenous septic complications are also more frequently observed in patients with PLA caused by *K. pneumoniae* than with other pathogens [23]. As patients are susceptible to septic pulmonary emboli, chest X-ray is recommended. Multiple, ill-defined peripheral round opacities on X-ray indicate the need for further imaging, commonly chest CT. As recommended, our patient underwent an X-ray, which did not reveal changes suggestive of thromboembolism.

In terms of microbiological diagnosis, a *K. pneumoniae* isolate taken from a blood or liver abscess with the hypermucoviscous phenotype is suggestive of an invasive *K. pneumoniae* strain, and the attending clinician should be notified as soon as possible [26].

K. pneumoniae endophthalmitis classically presents with swelling, redness, sudden onset of blurred vision, and pupillary hypopyon [12]. The diagnosis is confirmed by positive swab microbiology or blood cultures [3, 27]. The visual outcome tends to be poor, with sight limited to hand motion if light can be perceived. Good vision at diagnosis is a predictor of better visual outcomes [28]. Our patient had all the criteria of a bad prognosis. Initial blood cultures were positive for *K. pneumoniae* but swab microbiology was negative. This is understandable since the patient was already on antibiotic treatment when the specimen was collected.

The correct diagnosis of EE is often delayed or the disease is even initially misdiagnosed. In 45% of patients, ocular symptoms were the initial manifestation of *K. pneumoniae* septicemia, in which a liver abscess was subsequently discovered. Fulminant rapid progression of endophthalmitis was the typical clinical course [12]. Most

patients with EE have a poor visual outcome. This is generally attributed to the highly virulent organism as well as delayed recognition. Yang et al. [12] reported that a more than 2-day delay in the initiation of treatment for EE resulted in a severe visual outcome. Chen et al. [29] in 2019 also reported that poor initial VA (OR = 4.6, 95% CI 1.6–13.4, p = 0.004), positive K. pneumoniae aqueous or/and vitreous humor culture (OR = 4.9, 95% CI 0.9–26.4, p = 0.059), and the diagnosis of EE before PLA (OR = 5.1, 95% CI 1.6–26.6, p = 0.007) were important risk factors for poor visual outcomes. However, sometimes useful vision can be preserved in patients treated with intravitreal antibiotic injections and/or vitrectomy.

In our case, the duration of ocular symptoms before the diagnosis of EE was not shorter than 2 days, and the VA was already impaired at admission. Although the patient was treated with intravenous antibiotics before the correct diagnosis of EE, we considered that these treatments were incomplete. As seen in our case, some patients were reported to have a rapid deterioration of VA; this sudden aggravation of VA should be taken into consideration when managing patients.

Our empirical antibiotic choice and the duration of treatment are similar to those reported elsewhere in the literature [19, 30]. The duration of treatment is determined by the resolution of fever, neutrophilia, and liver abscess. In the case presented, a 4-week course of antibiotic therapy (cephalosporin plus metronidazole) was completed. Cephalosporins have a good and fast penetration to the aqueous humor of the eye, cerebrospinal, synovial, and pericardial fluid [19, 30]. The liver abscess itself requires early percutaneous drainage, like in our case, but sometimes surgical treatment is needed.

This case report reminds us that a liver abscess should be thought of in patients with high fever and markedly high C-reactive protein. Physicians should recognize the potential for extrahepatic septic metastases and their complications, and a strong multidisciplinary therapy should be administered immediately to prevent PLA complications, including EE.

Statement of Ethics

All procedures performed were in accordance with the ethical standards of the institutional and/or national research committee.

Conflict of Interest Statement

The authors have no conflicts of interest to declare.

Funding Sources

Author Contributions

The authors received no financial support.

All authors contributed equally to the writing of this paper.

References

- 1 Martin RM, Bachman MA. Colonization, infection, and the accessory genome of Klebsiella pneumoniae. Front Cell Infect Microbiol. 2018 Jan;8:4.
- 2 Karama EM, Willermain F, Janssens X, Claus M, Van den Wijngaert S, Wang JT, et al. Endogenous endophthalmitis complicating Klebsiella pneumoniae liver abscess in Europe: case report. Int Ophthalmol. 2008 Apr;28(2):111–3.
- 3 Tan YM, Chee SP, Soo KC, Chow P. Ocular manifestations and complications of pyogenic liver abscess. World J Surg. 2004 Jan;28(1):38–42.
- 4 Chung DR, Lee SS, Lee HR, Kim HB, Choi HJ, Eom JS, et al.; Korean Study Group for Liver Abscess. Emerging invasive liver abscess caused by K1 serotype Klebsiella pneumoniae in Korea. J Infect. 2007 Jun;54(6):578–83.
- 5 Cheng DL, Liu YC, Yen MY, Liu CY, Wang RS. Septic metastatic lesions of pyogenic liver abscess. Their association with Klebsiella pneumoniae bacteremia in diabetic patients. Arch Intern Med. 1991 Aug;151(8):1557–9.
- 6 Fang CT, Lai SY, Yi WC, Hsueh PR, Liu KL, Chang SC. Klebsiella pneumoniae genotype K1: an emerging pathogen that causes septic ocular or central nervous system complications from pyogenic liver abscess. Clin Infect Dis. 2007 Aug;45(3):284–93.
- 7 Singh S, Chaudhary P, Saxena N, Khandelwal S, Poddar DD, Biswal UC. Treatment of liver abscess: prospective randomized comparison of catheter drainage and needle aspiration. Ann Gastroenterol. 2013;26(4):332–9.
- 8 Alvarez Pérez JA, González JJ, Baldonedo RF, Sanz L, Carreño G, Junco A, et al. Clinical course, treatment, and multivariate analysis of risk factors for pyogenic liver abscess. Am J Surg. 2001 Feb;181(2):177–86.
- 9 Abdul-Hamid A, Bailey SJ. Klebsiella pneumoniae liver abscess and endophthalmitis. BMJ Case Rep. 2013 Apr; 2013:bcr 2013008690.
- 10 Pang TC, Fung T, Samra J, Hugh TJ, Smith RC. Pyogenic liver abscess: an audit of 10 years' experience. World J Gastroenterol. 2011 Mar;17(12):1622–30.

- 11 Chen YJ, Kuo HK, Wu PC, Kuo ML, Tsai HH, Liu CC, et al. A 10-year comparison of endogenous endophthalmitis outcomes: an east Asian experience with Klebsiella pneumoniae infection. Retina. 2004 Jun;24(3):383–90.
- 12 Yang CS, Tsai HY, Sung CS, Lin KH, Lee FL, Hsu WM. Endogenous Klebsiella endophthalmitis associated with pyogenic liver abscess. Ophthalmology. 2007 May;114(5):876– 80.
- 13 Fujita M, Takahashi A, Imaizumi H, Hayashi M, Okai K, Abe K, et al. Endogenous Endophthalmitis Associated with Pyogenic Liver Abscess Caused by Klebsiella pneumoniae. Intern Med. 2019 Sep;58(17):2507–14.
- 14 Fung CP, Lin YT, Lin JC, Chen TL, Yeh KM, Chang FY, et al. Klebsiella pneumoniae in gastrointestinal tract and pyogenic liver abscess. Emerg Infect Dis. 2012 Aug;18(8):1322– 5.
- 15 Yang CC, Yen CH, Ho MW, Wang JH. Comparison of pyogenic liver abscess caused by non-Klebsiella pneumoniae and Klebsiella pneumoniae. J Microbiol Immunol Infect. 2004 Jun;37(3):176–84.
- 16 Wang JH, Liu YC, Lee SS, Yen MY, Chen YS, Wang JH, et al. Primary liver abscess due to Klebsiella pneumoniae in Taiwan. Clin Infect Dis. 1998 Jun;26(6):1434–8.
- 17 Park IH, Jun CH, Wi JW, Park SY, Lee WS, Jung SI, et al. Prevalence of and risk factors for endogenous endophthalmitis in patients with pyogenic liver abscesses. Korean J Intern Med (Korean Assoc Intern Med). 2015 Jul;30(4):453–9.
- 18 Lee SS, Chen YS, Tsai HC, Wann SR, Lin HH, Huang CK, et al. Predictors of septic metastatic infection and mortality among patients with Klebsiella pneumoniae liver abscess. Clin Infect Dis. 2008 Sep;47(5):642–50.
- 19 Wong WM, Wong BC, Hui CK, Ng M, Lai KC, Tso WK, et al. Pyogenic liver abscess: retrospective analysis of 80 cases over a 10-year period. J Gastroenterol Hepatol. 2002 Sep;17(9):1001-7.

- 20 Barakate MS, Stephen MS, Waugh RC, Gallagher PJ, Solomon MJ, Storey DW, et al. Pyogenic liver abscess: a review of 10 years' experience in management. Aust N Z J Surg. 1999 Mar;69(3):205–9.
- 21 Mischinger HJ, Hauser H, Rabl H, Quehenberger F, Werkgartner G, Rubin R, et al. Pyogenic liver abscess: studies of therapy and analysis of risk factors. World J Surg. 1994 Nov–Dec;18(6):852–7.
- 22 Golia P, Sadler M. Pyogenic liver abscess: klebsiella as an emerging pathogen. Emerg Radiol. 2006 Nov;13(2):87–8.
- 23 Alsaif HS, Venkatesh SK, Chan DS, Archuleta S. CT appearance of pyogenic liver abscesses caused by Klebsiella pneumoniae. Radiology. 2011 Jul;260(1):129–38.
- 24 Niknejad MT, Gaillard F. Hepatic hydatid infection. Radiopaedia. https://radiopaedia. org/articles/hepatic-hydatid-infection?lang=us.
- 25 Bickle I, Gaillard F. Hepatic abscess. Radiopaedia. https://radiopaedia.org/articles/hepatic-abscess-1.
- Turton JF, Baklan H, Siu LK, Kaufmann ME, Pitt TL. Evaluation of a multiplex PCR for detection of serotypes K1, K2 and K5 in Klebsiella sp. and comparison of isolates within these serotypes. FEMS Microbiol Lett. 2008 Jul;284(2):247–52.
- 27 Sheu SJ, Kung YH, Wu TT, Chang FP, Horng YH. Risk factors for endogenous endophthal-mitis secondary to klebsiella pneumoniae liver abscess: 20-year experience in Southern Taiwan. Retina. 2011 Nov;31(10):2026–31.
- 28 Lee S, Um T, Joe SG, Hwang JU, Kim JG, Yoon YH, et al. Changes in the clinical features and prognostic factors of endogenous endophthalmitis: fifteen years of clinical experience in Korea. Retina. 2012 May;32(5):977–84.
- 29 Chen YH, Li YH, Lin YJ, Chen YP, Wang NK, Chao AN, et al. Prognostic Factors and Visual Outcomes of Pyogenic Liver Abscess-Related Endogenous Klebsiella pneumoniae Endophthalmitis: A 20-year retrospective review. Sci Rep. 2019 Jan;9(1):1071.
- 30 Álvarez Pérez JA, González JJ, Baldonedo Cernuda RF, Sanz Álvarez L. Pyogenic liver abscesses. Cir Esp (Engl Ed). 2001;70(3):164– 72.