

PULMONOLOGY

PULMONOLOGY [©]
JOURNAL

HAMMAN

HAMMAN

STYLES

STYLE

www.journalpulmonology.org

LETTER TO THE EDITOR

Concomitant allergic bronchopulmonary aspergillosis and eosinophilic granulomatosis with polyangiitis after *Aspergillus niger* infection



Aspergillus species can cause lung disease by direct infection, such as invasive pulmonary aspergillosis (IPA), aspergillosis, etc.; or by hypersensitivity reactions to fungal proteins, such as allergic bronchopulmonary aspergillosis (ABPA). We here describe a patient that simultaneously developed ABPA and eosinophilic granulomatosis with polyangiitis (EGPA) in the context of an Aspergillus niger airway infection and discuss the overlapping criteria of these conditions.

A 27-year-old Indian male, resident in Portugal for the past two years, presented mild intermittent bronchial asthma. He developed progressive non-productive cough and dyspnoea over the course of six weeks, and was admitted to the emergency department for the sudden onset of intense right chest pain.

Physical examination was unremarkable. Blood tests revealed leucocytosis ($13.1 \times 10^9/L$), with neutrophilia ($10.7 \times 10^9/L$), eosinophilia ($1.5 \times 10^9/L$) and elevated C-reactive protein (CRP) 9.4mg/dL (normal <0.5). Imaging showed a 6 cm-long right hilar mass, extending to the pleura and enlarged hilar lymph nodes. Bronchoscopy observed bulky secretions obstructing the anterior segment of the right upper lobe (RB3). Cultures of bronchial aspirate, lavage and biopsies were all positive for *Aspergillus niger*. Eosinophils were abundant on bronchial aspirate, with *Charcot-Leyden* crystals, and in bronchial biopsies.

The patient was hospitalized and voriconazole was initiated. Two weeks later, voriconazole was changed to liposomal amphotericin B due to drug-induced hepatotoxicity. After three weeks of antifungal treatment, no clinical improvement was observed (increasing fever, neutrophilia $13.84\times10^{\circ}9/L$, CRP 27.59mg/dL). Imaging showed a growing lung mass with suspected superinfection (Fig. 1A-D). Empirical piperacillin-tazobactam and vancomycin were initiated. After 10 days of antibiotic therapy, neutrophilia and CRP had diminished $(8.9\times10^{\circ}9/L,~7.34\text{mg/dL},~\text{respectively})$. However, anaemia developed (Hb 8.6g/dL,~normal~13.0-17.5) and clinical manifestations continued to deteriorate, with asthenia, fever, dyspnoea and cough.

In view of the poor response to antifungals and antibiotics, alternative diagnoses were considered. Further investigations showed elevated total IgE (5175IU/mL, normal <100), eosinophilia (0.71 \times 10 9 /L), negative procalcitonin (while CRP again increased to 13.29mg/dL), positive p- antineutrophil cytoplasmic antibodies (ANCA) and anti-myeloperoxidase (MPO) (8.5IU/ml, negative <3.5), while c-ANCA and anti-proteinase 3 (PR3) were negative. Specific IgE (sIgE) and specific IgG (sIgG) to Aspergillus fumigatus were strongly positive (sIgE 9.16kU/L, normal <0.35; sIgG 281.00mgA/l, normal <83.00). Skin prick test to Aspergillus fumigatus was positive (3mm).

At this point, the patient fulfilled diagnostic criteria for both ABPA and EGPA (Table 1). Despite the initial evidence of fungal colonization/infection and subsequent bacterial superinfection, it was considered that T2 inflammation played the dominant role in the disease. Methylprednisolone was started at 1mg/kg/day, together with itraconazole. Nasal computed tomography (CT) scan during treatment with systemic glucocorticoids showed mild maxillary sinusitis.

Clinical recovery was rapid and occurred after two days of glucocorticoids, with resolution of fever and subsequently of asthenia and cough. On day 10, CRP (0.49mg/dL), blood eosinophils (0.09 \times 10 9 /L) and haemoglobin (13.8g/dL) were all normal.

The patient was discharged asymptomatic 20 days after initiating systemic corticosteroids. Itraconazole was maintained for 20 weeks and corticosteroids were tapered until suspension. At the end of antifungal treatment, the chest X-ray was normal (Fig. 1E) and there was no relapse of the symptoms. Four months after discharge, CT scan showed reduced lung mass but large varicoid bronchiectasis in both lungs, particularly in the right upper lobe (Fig. 1F-H).

This is a rare case of simultaneous development of ABPA and EGPA in the context of *Aspergillus niger* pulmonary infection. The identification of *Aspergillus* in airway samples complicated ABPA/EGPA diagnosis. On hospitalization, "proven IPA" could not be confirmed (no open lung biopsy was performed), but the patient fulfilled the criteria for "putative IPA" (Table 1). Novel criteria for invasive fungal disease were published by the EORTC/MSGERC consensus, ¹ after the described episode occurred.

Aspergillus is known to contribute to the development of ABPA³ and concomitant IPA and ABPA have been described.⁴

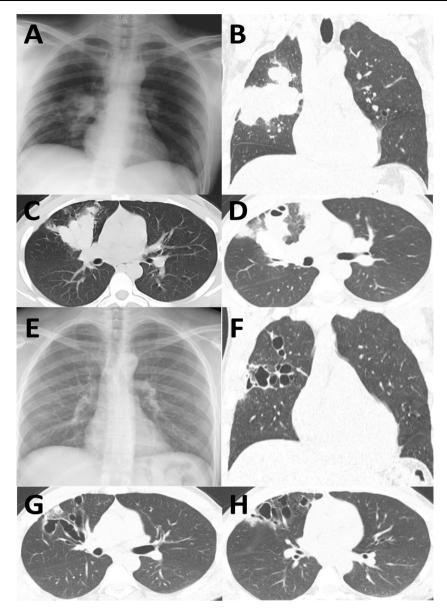

Fig. 1 Comparison of chest X-ray and CT at admission (A-D, a 6 cm-long right hilar mass is observed, extending to the pleura and enlarged hilar lymph nodes) and 4 months after disease resolution (E-H, large varicoid bronchiectasis in both lungs can be observed, particularly in the right upper lobe.).

In contrast, the role of *Aspergillus* in the pathophysiology of EGPA remains largely speculative. The relationship between ABPA and EGPA is also incompletely understood. Several diagnostic criteria are common to both diseases and differential diagnosis is recommended. Recently, reports described the sequential occurrence of allergic bronchopulmonary mycosis (ABPM) and EGPA, or vice versa. How one established disease may be predisposed to the other is unknown but may include eosinophil recruitment by Th2-driven ABPM, or EGPA lung tissue damage and sequelae predisposing to fungal colonization and subsequent hypersensitivity.

Concomitant ABPA and EGPA at presentation seem to be rarer than sequential development. In the case described here, no past investigations were available. However, the patient was largely healthy before this episode, and we consider that ABPA and EGPA occurred simultaneously. To the best of our knowledge, only three other cases of simultaneous ABPA/EGPA have been reported. 7

The possibility that EGPA and ABPA may co-exist in the same patient has important clinical implications. Besides differential diagnosis at presentation, long-term follow-up of one disease should explore for "de novo" development of the other disease. A fine understanding of the mechanisms involved in ABPA, EGPA, or their simultaneous presentation, will be required for the choice of targeted therapies.

Data availability

Informed consent was signed by the patient.

Table 1 Diagnostic criteria of IPA, ABPA, EGPA. Criteria fulfilled by the patient are indicated by "+", while unfulfilled criteria are marked "-". NA, not assessed; NT, not tested.

Disease and diagnostic criteria	Present in this case
Putative invasive pulmonary aspergillosis - all four criteria must be met (Blot SI, et al. Am J Respir Crit Care Med. 2012 Jul 1;186(1):56-64.	
1. Aspergillus-positive lower respiratory tract specimen culture (= entry criterion)	+
2. Compatible signs and symptoms (one of the following)	+
• Fever refractory to at least 3 days of appropriate antibiotic therapy	-
o Recrudescent fever after a period of defervescence of at least 48 h while still on antibiotics and	
without other apparent cause	+
o Pleuritic chest pain	NA
∘ Pleuritic rub	+
∘ Dyspnoea	-
○ Haemoptysis	+
 Worsening respiratory insufficiency in spite of appropriate antibiotic therapy and ventilatory 	
support	+
3. Abnormal medical imaging by portable chest X-ray or CT scan of the lungs	+
4. Either 4a or 4b	•
4a. Host risk factors (one of the following conditions)	
• Neutropenia (absolute neutrophil count, <500/mm³) preceding or at the time of ICU admission	
Underlying haematological or oncological malignancy treated with cytotoxic agents	
Glucocorticoid treatment (prednisone equivalent, .20 mg/d)	
Congenital or acquired immunodeficiency	
4b. Semiquantitative Aspergillus-positive culture of BAL fluid (+ or ++), without bacterial growth	+
together with a positive cytological smear showing branching hyphae Aspergillus respiratory tract	
colonization	
ABPA - ISHAM criteria (Agarwal R, et al. Clin Exp Allergy. 2013 Aug;43(8):850-73.)	
Predisposing conditions	
Bronchial asthma Gustin films in	+
Cystic fibrosis Chlington oritoria (bath should be present)	•
Obligatory criteria (both should be present)	
• Total IgE>1000IU/ml*	+
 Positive Aspergillus specific IgE or skin prick test Other criteria (2 out of 3) 	+
• Raised Af IgG or precipitins	+
• Eosinophils>500 cells/uL	+
Radiological features consistent with ABPA	+
ABPA - Rosenberg-Patterson criteria (Rosenberg M, et al. Ann Intern Med. 1977; 86:405-414)	•
Major criteria	
1. Asthma	+
Presence of transient pulmonary infiltrates (fleeting shadows)	+
3. Immediate cutaneous reactivity to <i>A. fumigatus</i>	+
4. Elevated total serum IgE	+
5. Precipitating antibodies against A. fumigatus	+
6. Peripheral blood eosinophilia	+
7. Elevated serum IgE and IgG to A. fumigatus	+
8. Central/proximal bronchiectasis with normal tapering of distal bronchi	+
Minor criteria	
1. Expectoration of golden brownish sputum plugs	-
2. Positive sputum culture for Aspergillus species	+
3. Late (Arthus-type) skin reactivity to A. fumigatus	NT
EGPA (Masi AT, et al. Arthritis Rheum. 1990 Aug; 33(8):1094-100. & Jennette JC, et al. Arthritis Rheum.	
1994 Feb; 37(2):187-92). The presence of four or more criteria yields a sensitivity of 85% and a speci-	
ficity of 99.7%. Four or more criteria:	
o Asthma (wheezing, expiratory rhonchi)	+
○ Eosinophilia of more than 10% in peripheral blood*	+
o Paranasal sinusitis	+
o Pulmonary infiltrates (may be transient)	+
o Histological proof of vasculitis with extravascular eosinophils	+
 Mononeuritis multiplex or polyneuropathy 	_

Authors' contributions

IAC and FSR were attending physicians during hospitalization and follow-up, collected the data and prepared the manuscript. ML, FL, CV and ER were attending physicians for the patient during hospitalization and collected patient's data. JSC and TA contributed to the diagnosis and the manuscript.

Conflicts of interest

The authors report no conflicts of interests regarding this manuscript. FSR reports speaker and advisory fees from AstraZeneca, Novartis, Sanofi, GSK, Teva, Takeda, Kedrion and Lusomedicamenta, all outside the submitted work.

References

- Donnelly JP, Chen SC, Kauffman CA, Steinbach WJ, Baddley JW, Verweij PE, et al. Revision and update of the consensus definitions of invasive fungal disease from the European Organization for Research and Treatment of Cancer and the Mycoses Study Group Education and Research Consortium. Clin Infect Dis. 2020 Sep 12;71(6):1367-76.
- Blot SI, Taccone FS, Van den Abeele AM, Bulpa P, Meersseman W, Brusselaers N, et al. A clinical algorithm to diagnose invasive pulmonary aspergillosis in critically ill patients. Am J Respir Crit Care Med. 2012 Jul 1;186(1):56–64.
- Gago S, Denning DW, Bowyer P. Pathophysiological aspects of Aspergillus colonization in disease. Med Mycol. 2019 Apr 1;57 (Supplement_2):S219-27.
- Ganassini A, Cazzadori A. Invasive pulmonary aspergillosis complicating allergic bronchopulmonary aspergillosis. Respir Med. 1995;89(2):143–5.
- Harada M, Imokawa S, Miwa S, et al. Chronic pulmonary aspergillosis may cause eosinophilic granulomatosis with polyangiitis via allergic bronchopulmonary aspergillosis. Oxford Med Case Reports. 2019;2019(2):63-6.

- Groh M, Pagnoux C, Baldini C, et al. Eosinophilic granulomatosis with polyangiitis (Churg-Strauss) (EGPA) Consensus Task Force recommendations for evaluation and management. Eur J Intern Med. 2015;26(7):545–53.
- 7. Ishiguro T, Takayanagi N, Takaku Y, Kagiyama N, Kurashima K, Sugita Y. Combined allergic bronchopulmonary aspergillosis and eosinophilic granulomatosis with polyangiitis: Three cases and a review of the literature. Intern Med. 2016;55(7):793–7.
- I. Alen Coutinho^{a,*,1}, M. Lopes^{b,1}, F. Lima^c, C. Ventura^b, E. Rabadão^b, T. Alfaro^d, J.S. da Cunha^b, F.S. Regateiro^{a,e,f}
- ^a Allergy and Clinical Immunology Unit, Centro Hospitalar e Universitário de Coimbra, Coimbra, Portugal
- ^b Infectious Diseases Unit, Centro Hospitalar e Universitário de Coimbra, Coimbra, Portugal
- ^c Internal Medicine Unit, Hospital Divino Espírito Santo de Ponta Delgada, Portugal
- ^d Pulmonology Unit, Centro Hospitalar e Universitário de Coimbra, Portugal
- ^e Faculty of Medicine, University of Coimbra, Portugal ^f ICBR - Coimbra Institute for Clinical and Biomedical Research, CIBB, Faculdade de Medicina, Universidade de Coimbra, Portugal

¹contributed equally.

*Corresponding author at: Serviço de Imunoalergologia, Centro Hospitalar Universitário de Coimbra, Praceta Professor Mota Pinto, 3000-075 Coimbra, Portugal. E-mail addresses: iolandaalen@gmail.com (I. Alen Coutinho), m.cardosolopes92@gmail.com (M. Lopes), eduardorabadao@chuc.min-saude.pt (E. Rabadão), saraiva@chuc.min-saude.pt (J.S. da Cunha). Received 3 December 2021; Accepted 22 December 2021 Available online 28 March 2022